



SHAMMA
CLINIC

Chronic Wounds

by Dr. Asad R. Shamma, MD FACS
Board Certified Vascular Surgeon

Case #1: Diabetic Foot Wound (DFW)

Wound present for 5 years



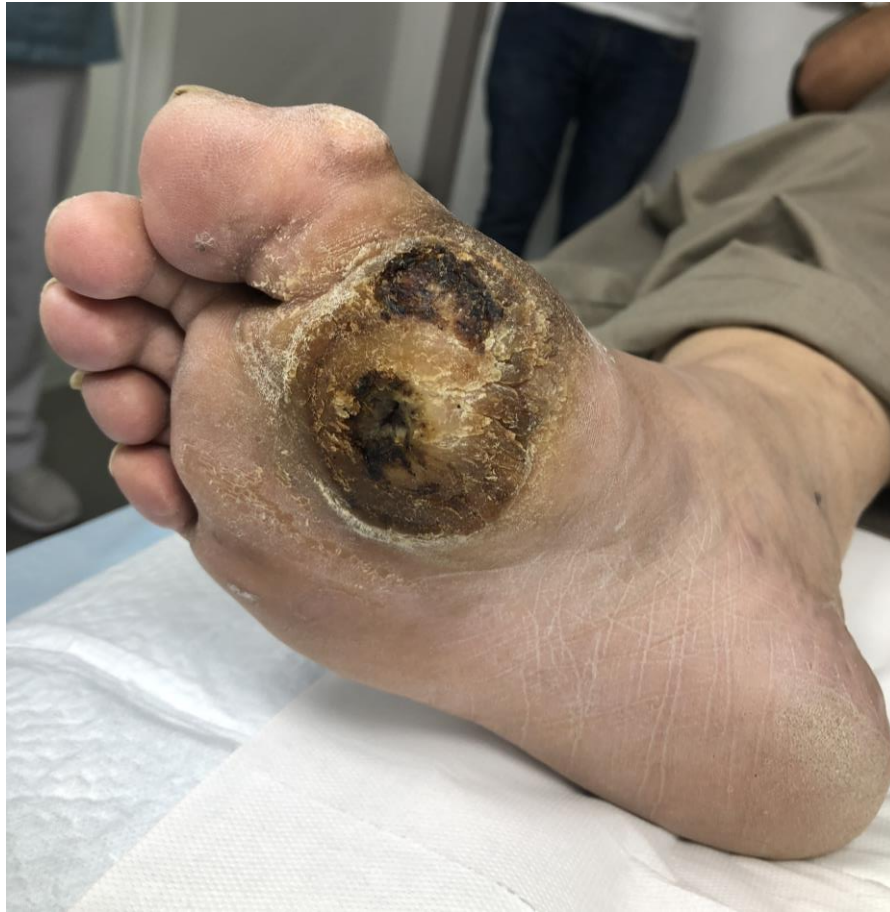

July – 24 - 2018

August – 2- 2018



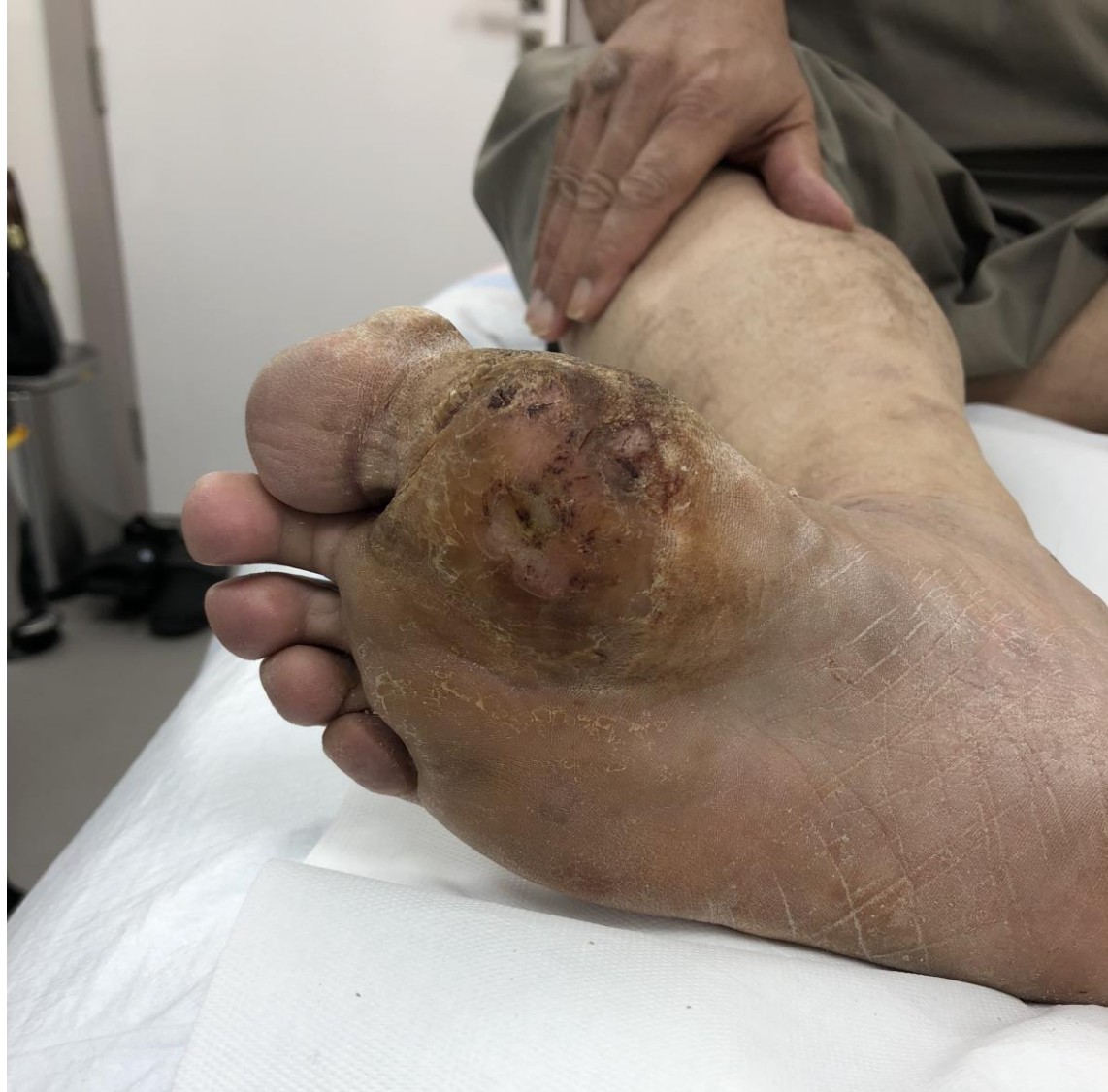

Total Healing in 15 days



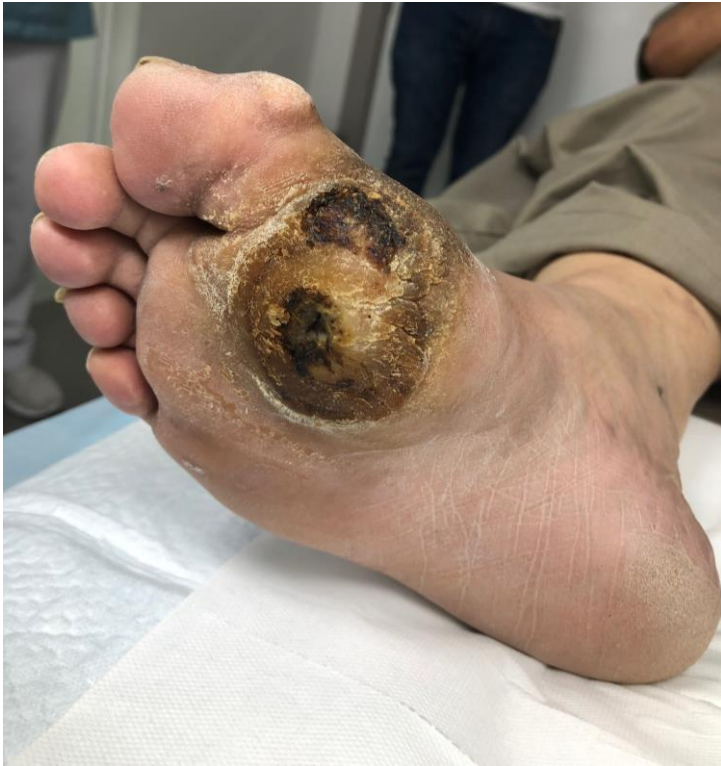

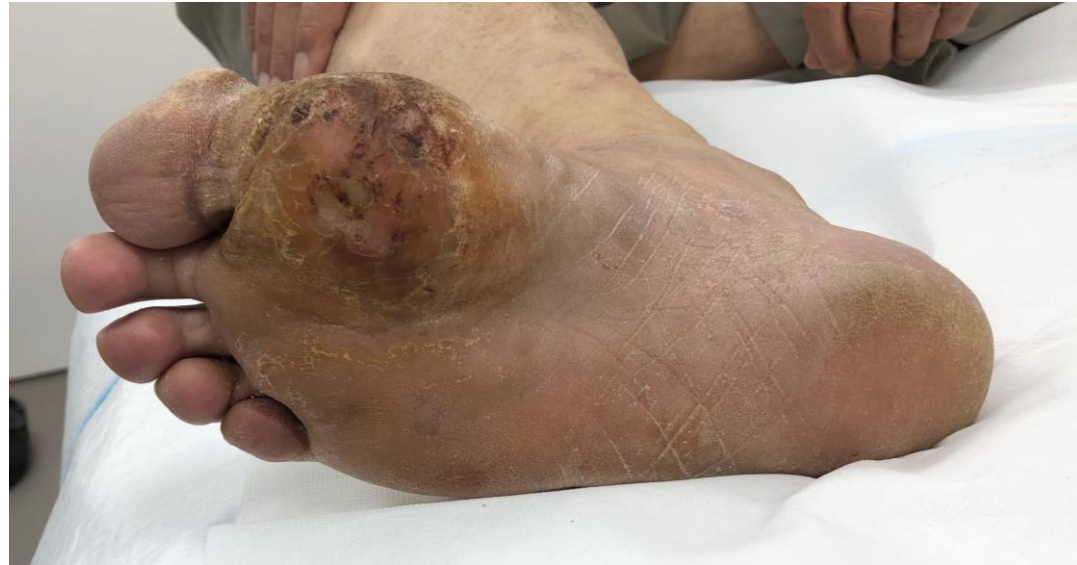

Treatment Rendered:

1. Wound Debridement
2. Off-loading

Case #2: Chronic Venous Ulcer

Wound present for 30 years



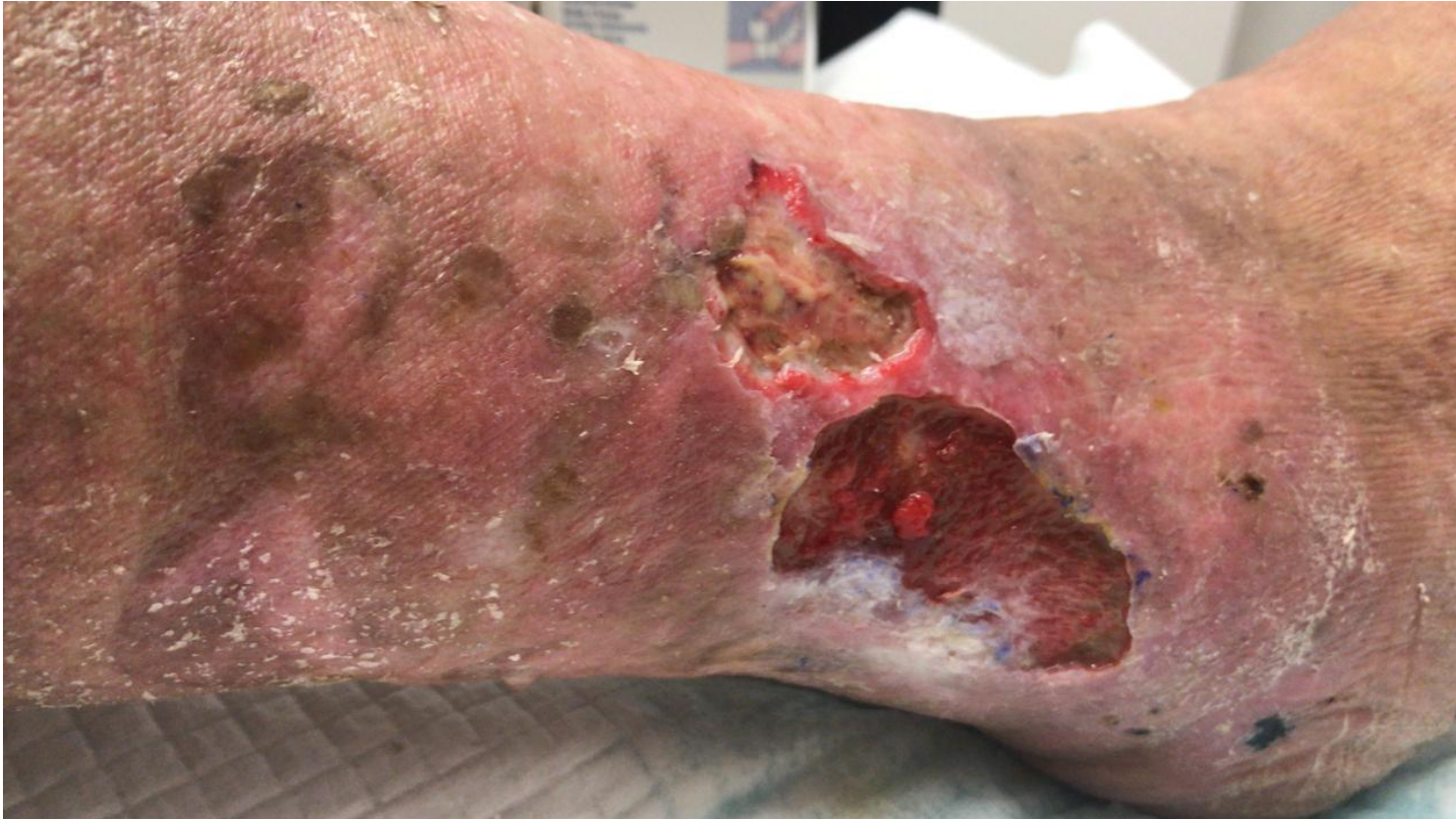

Feb – 19 - 2018

Feb – 22 - 2018



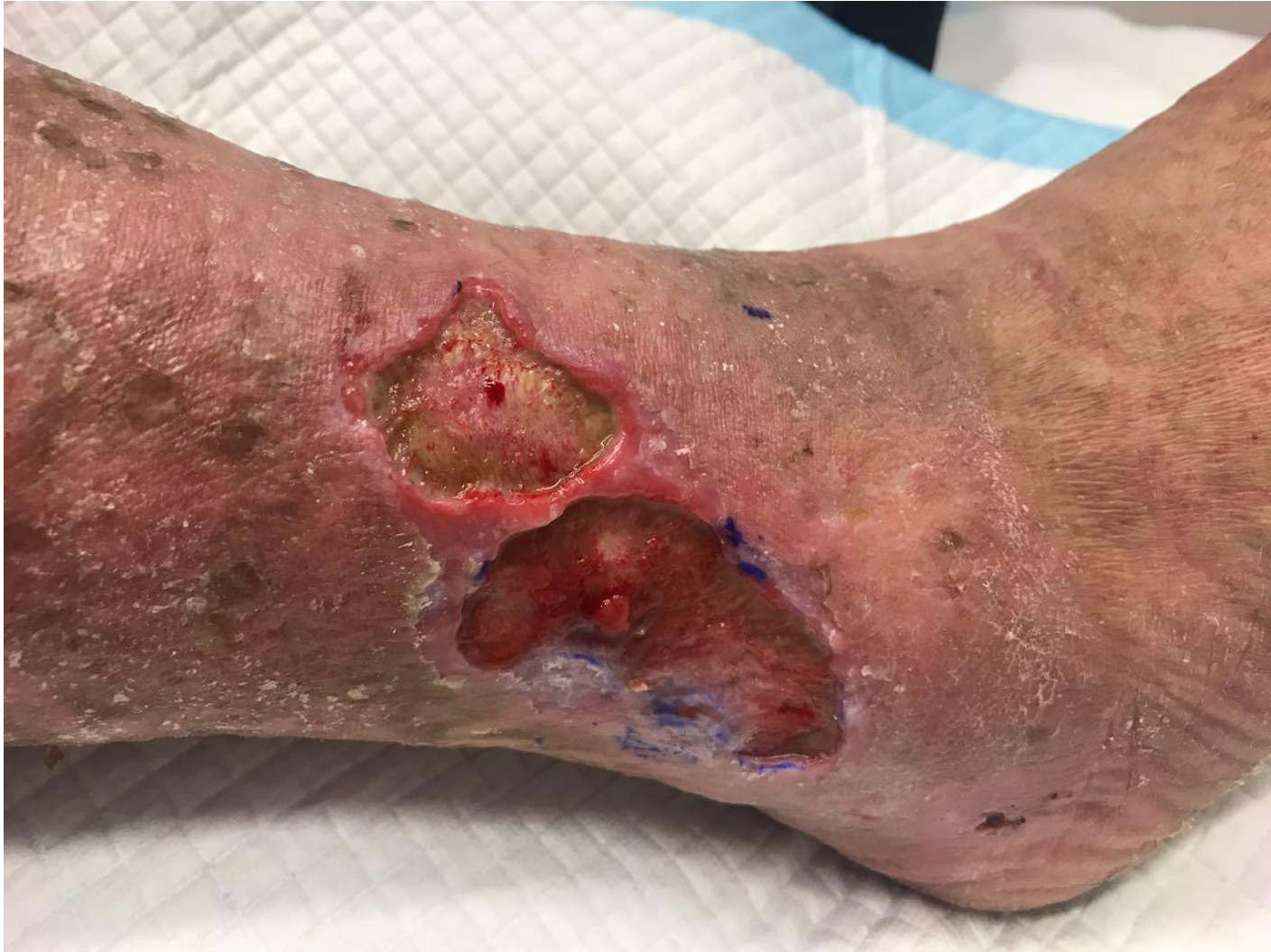

March – 1- 2018



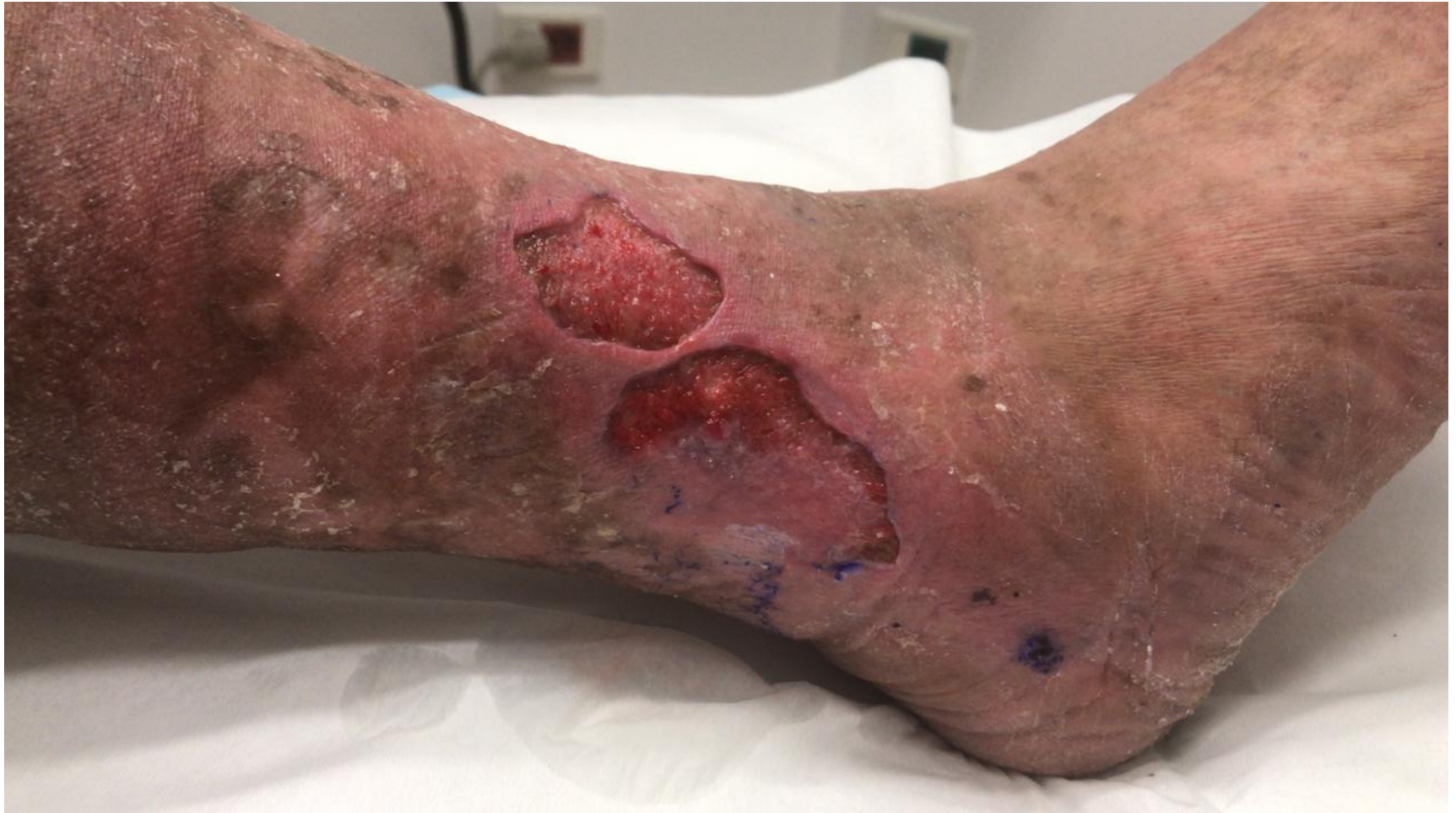

March – 5 - 2018



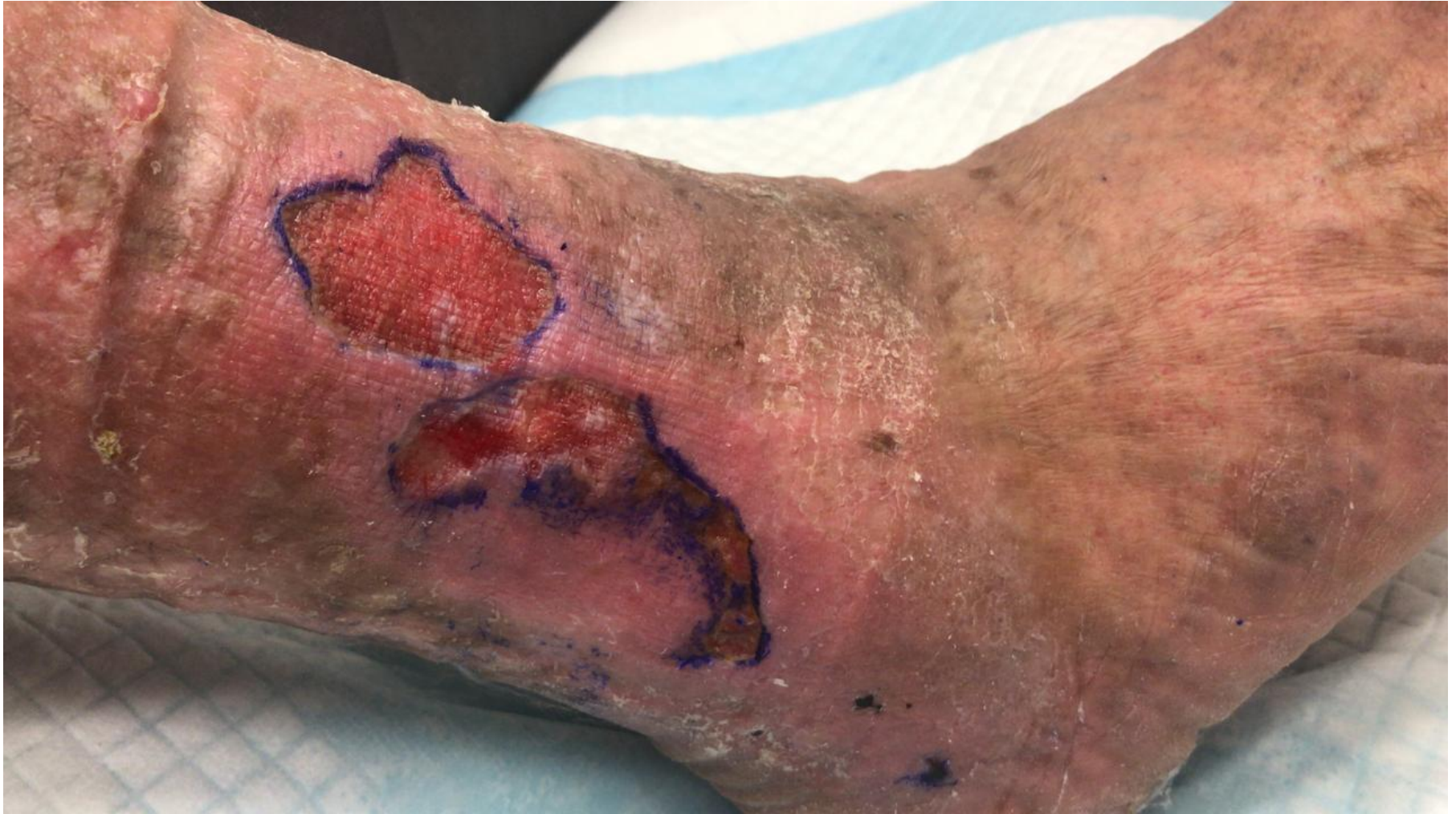

March – 12 - 2018



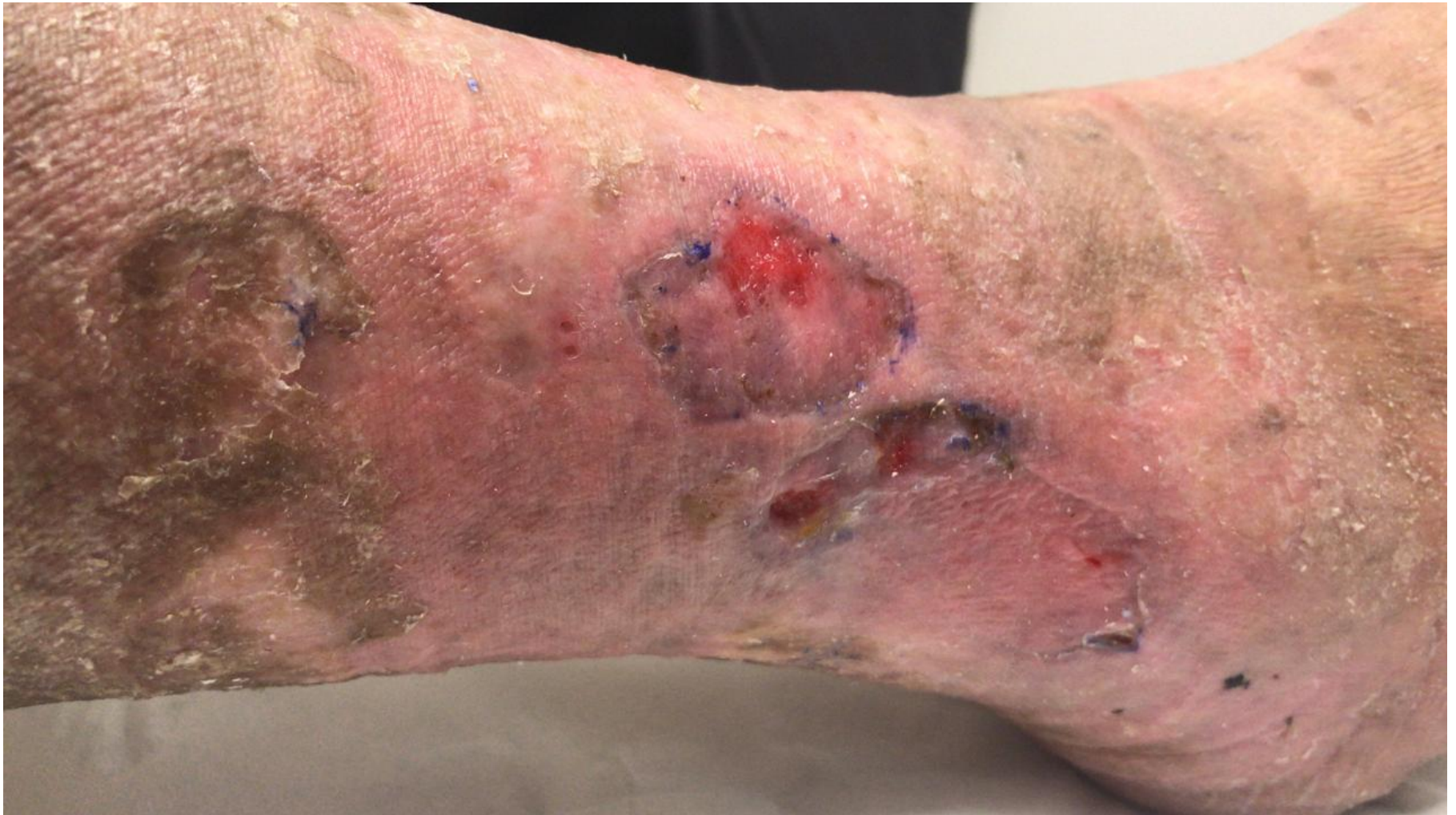

March – 15 - 2018



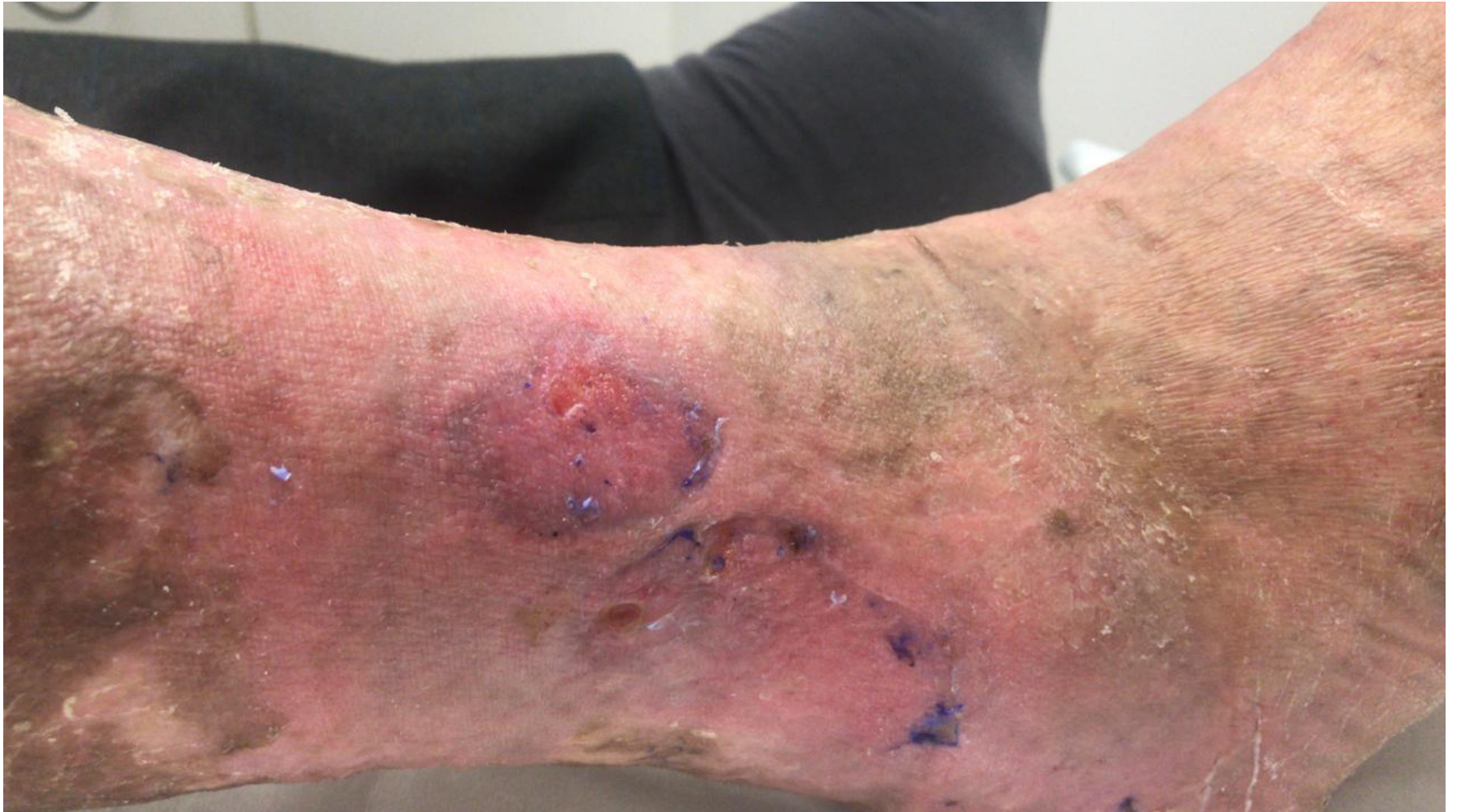

Total Healing in 26 days

Before



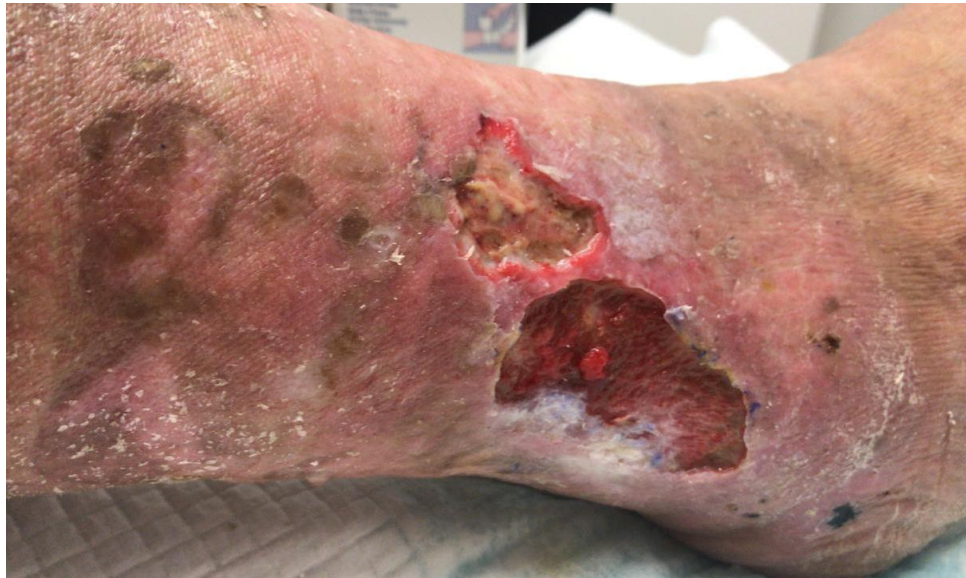

After



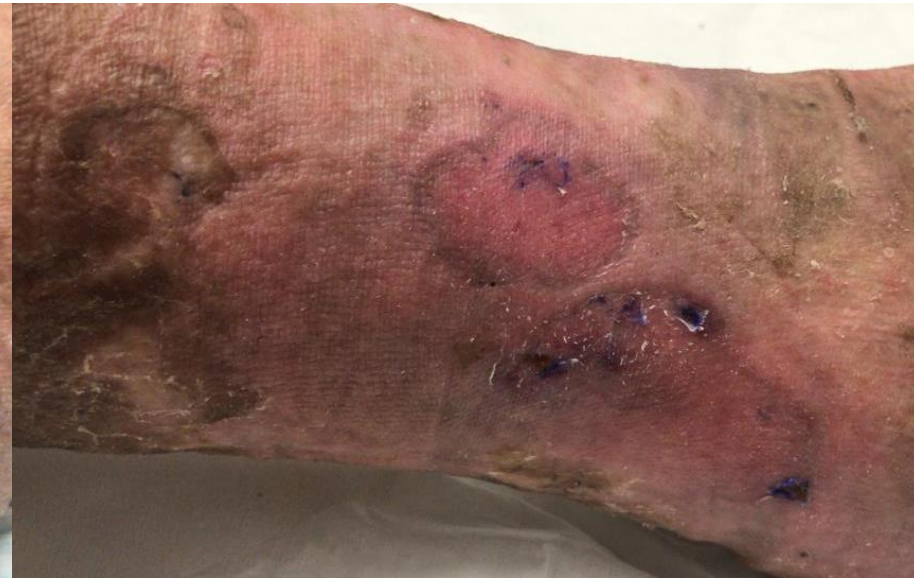

Treatment Rendered:

1. Ultrasound guided [sclerotherapy](#) of the varicose vein feeding the Venous Leg Ulcer
2. UNNA Boot (Compression Bandage) - Two (2) times per week

Case #3: Venous Stasis Ulcer

Wound present for 8 months



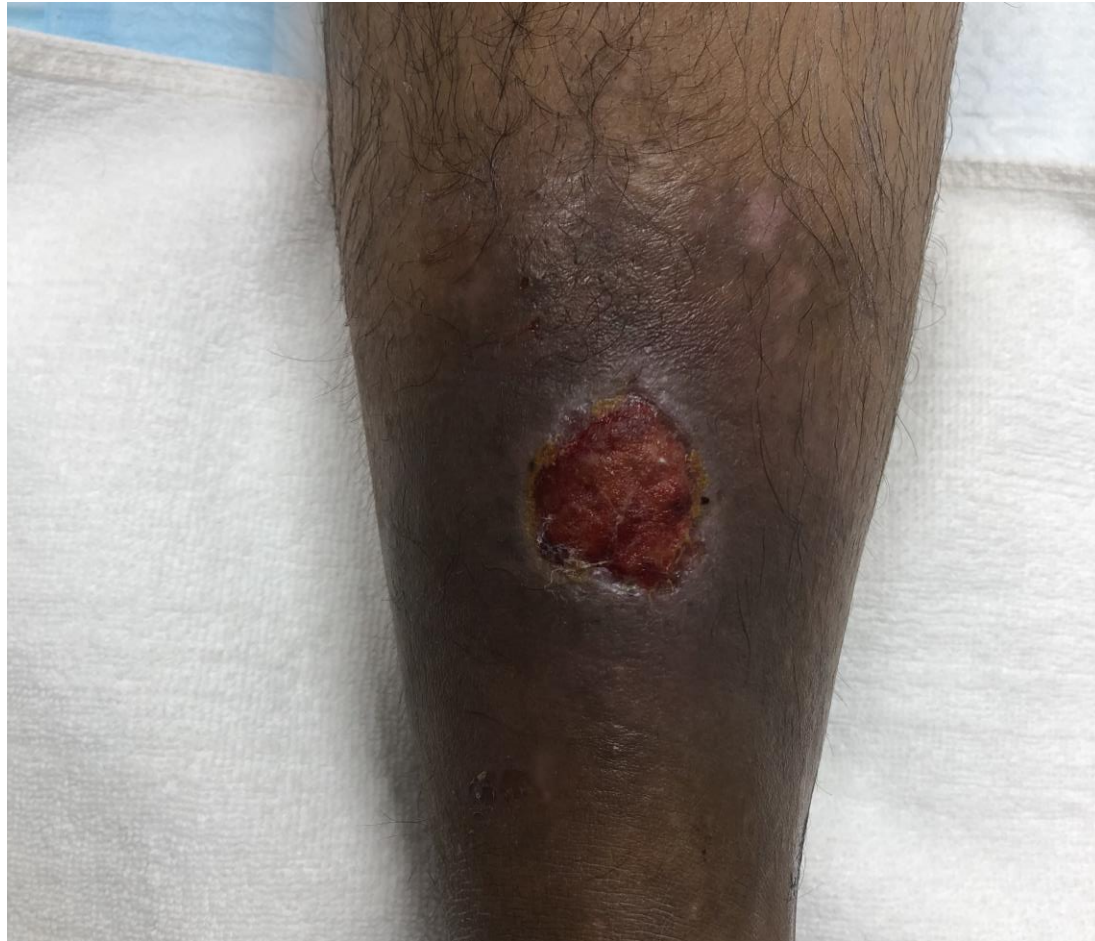

August – 8 - 2018

August – 8 - 2018



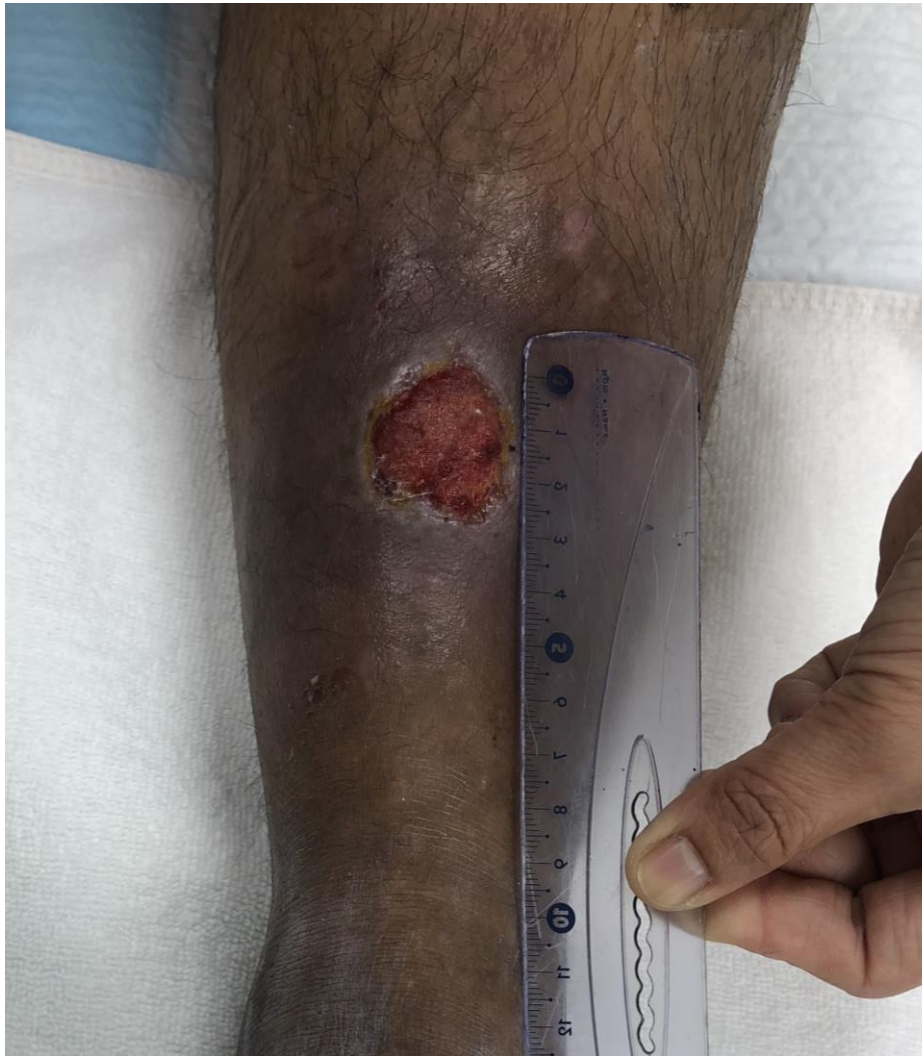

September – 22 - 2018



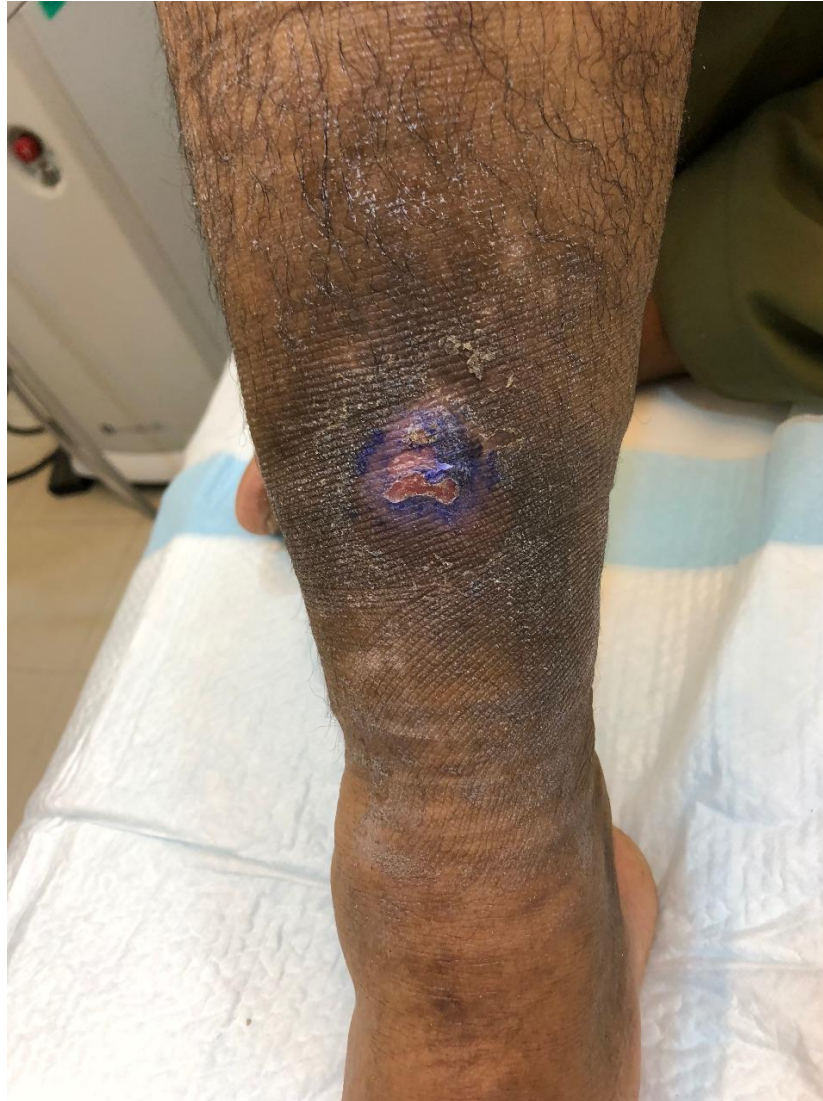

September – 25 - 2018



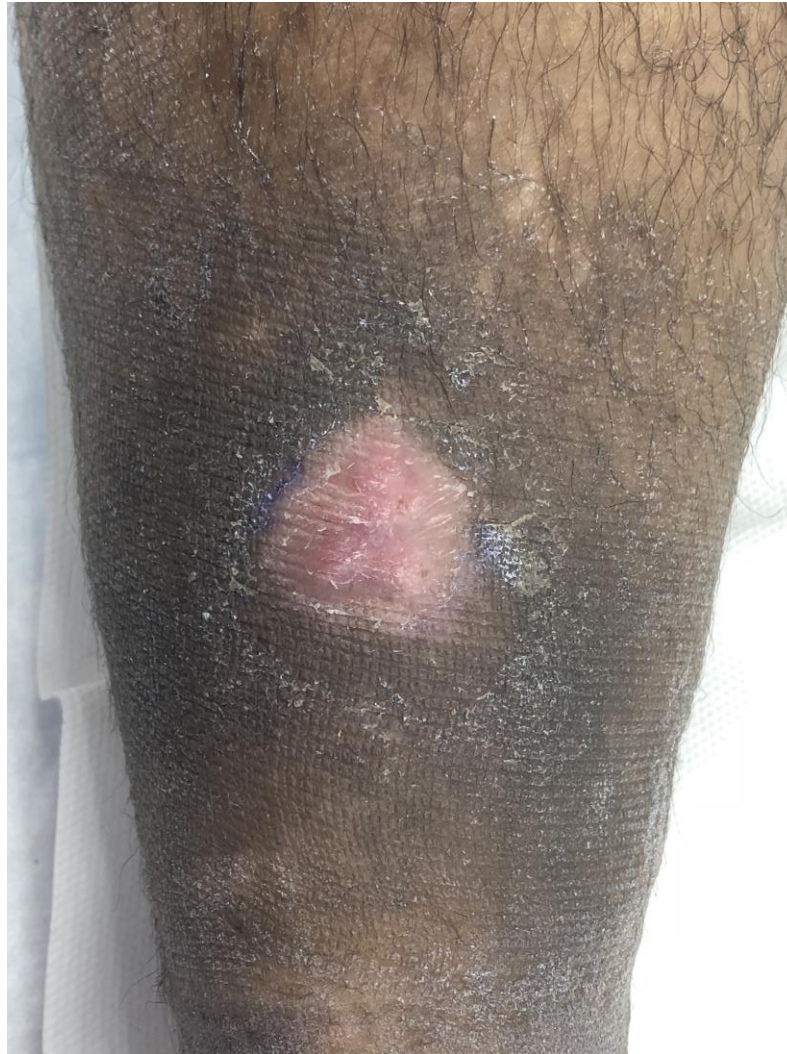

Total Healing in 42 days

Before



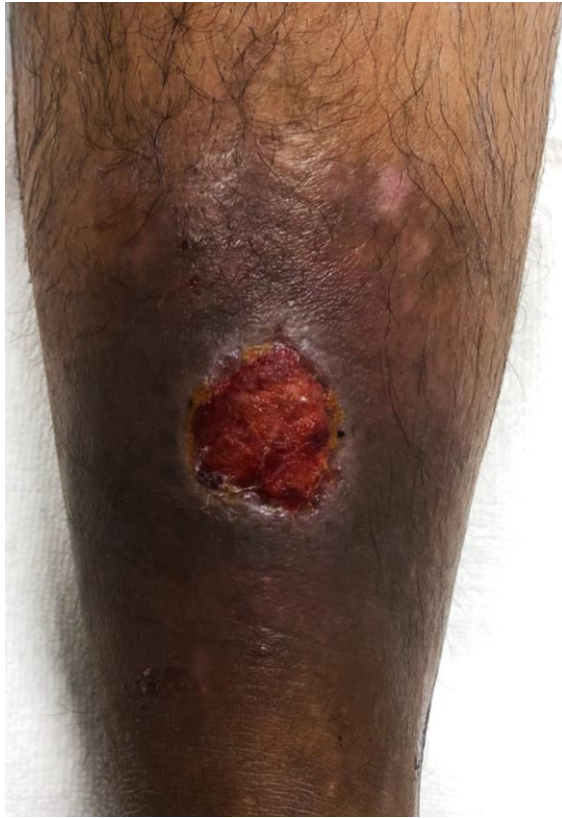

After



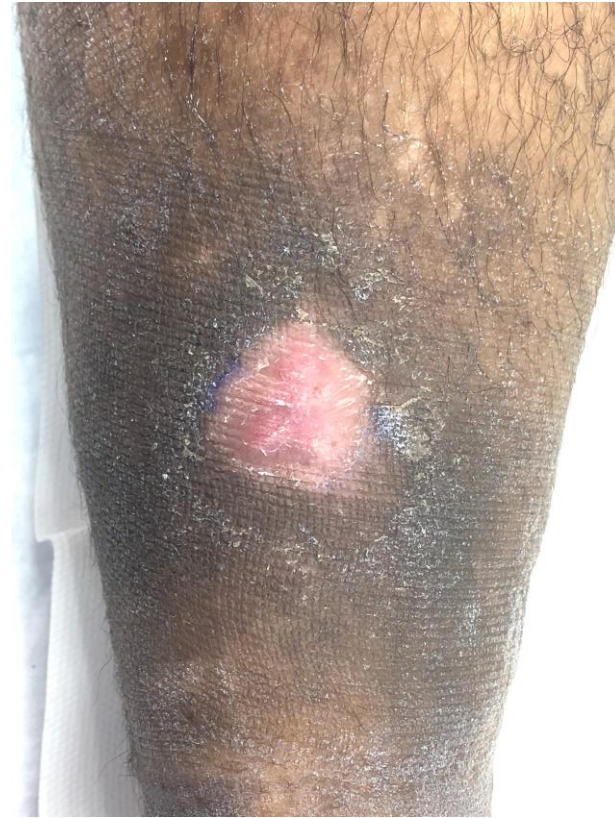

Treatment Rendered:

1. Ultrasound guided [sclerotherapy](#) of the varicose vein feeding the Venous Leg Ulcer
2. UNNA Boot (Compression Bandage) - Two (2) times per week

Case #4

Patient with Sickle Cell Anemia & Venous Insufficiency
suffering from this wound for 6 years



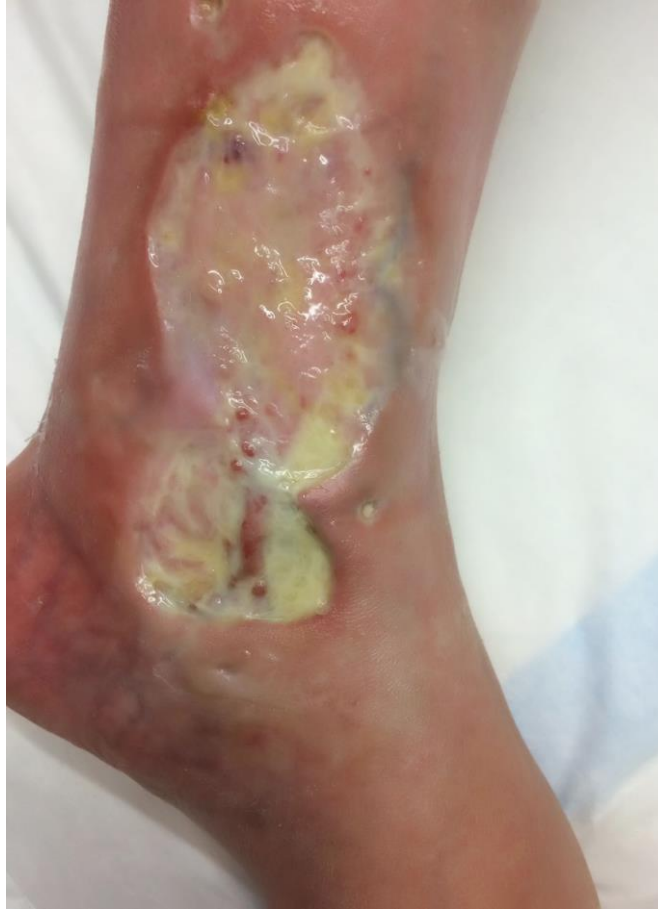

May – 16 - 2017

June – 16 - 2017



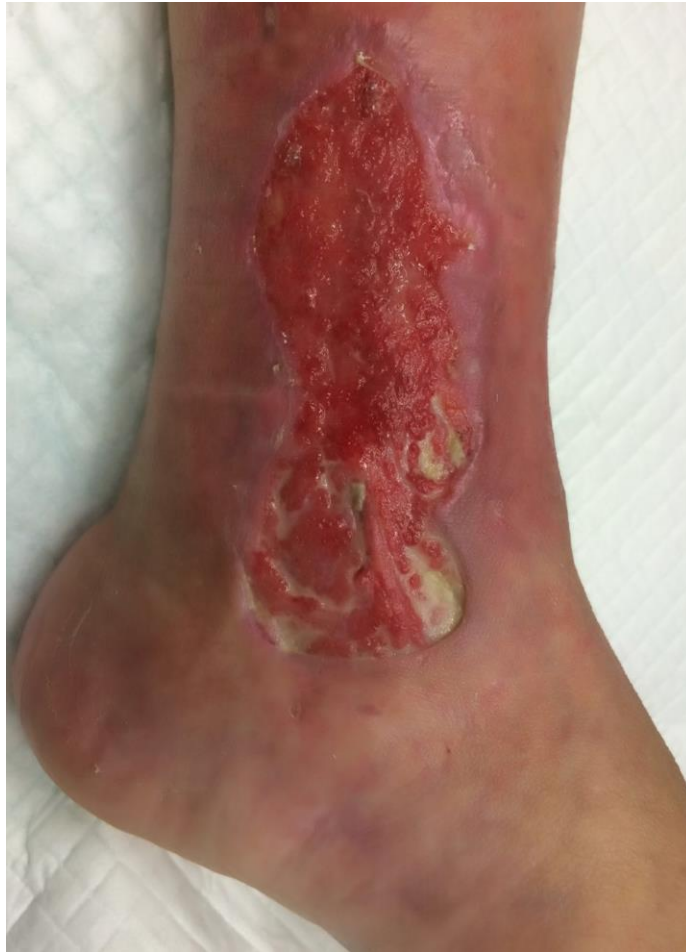

July – 1 - 2017



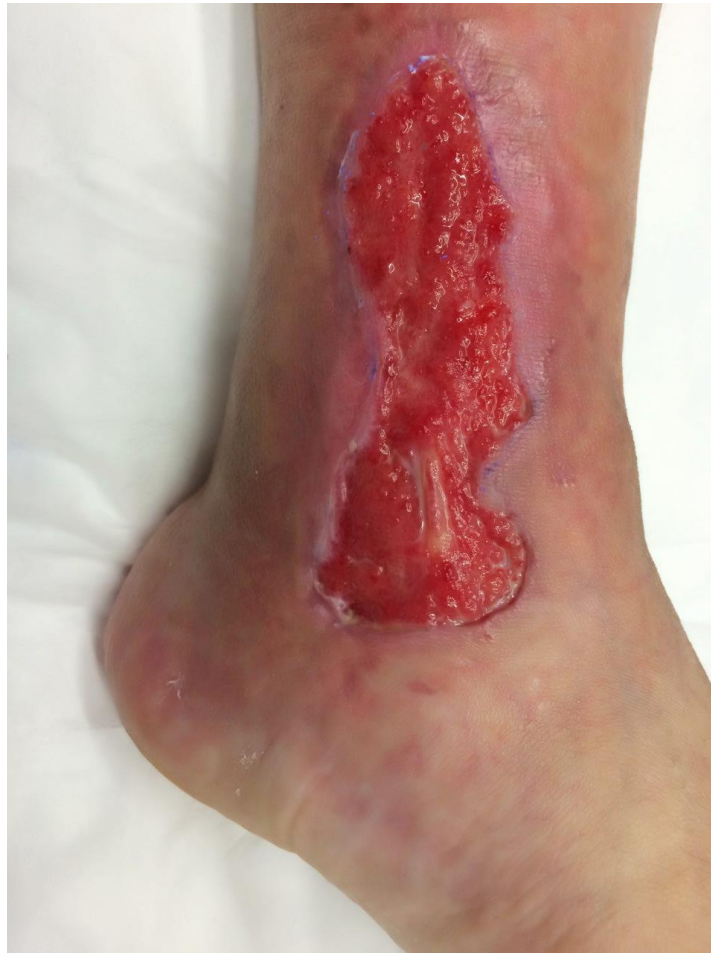

July – 19 - 2017



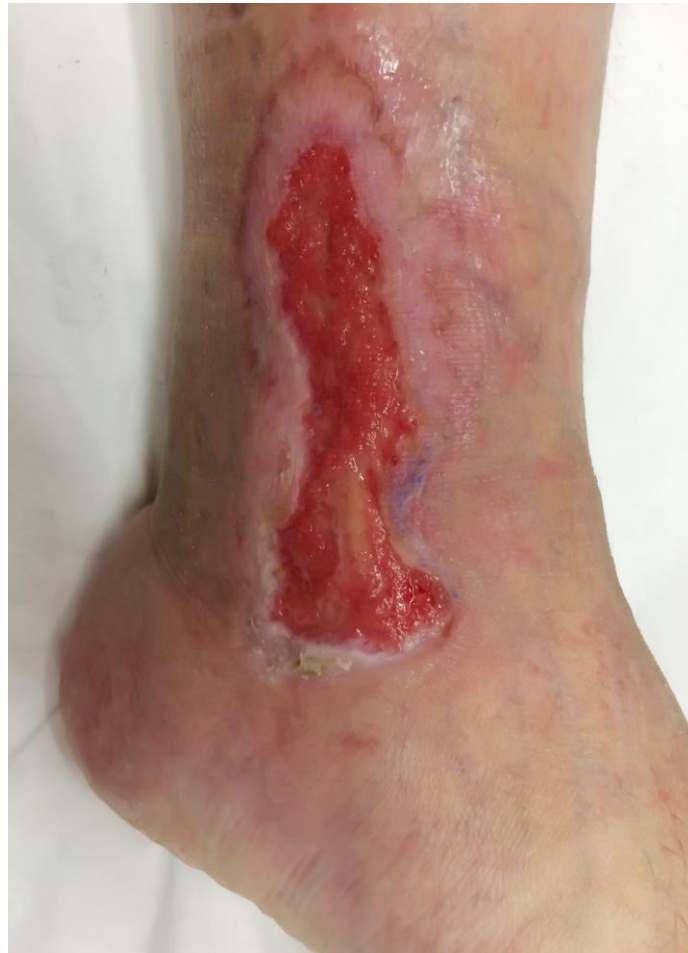

August – 9 - 2017



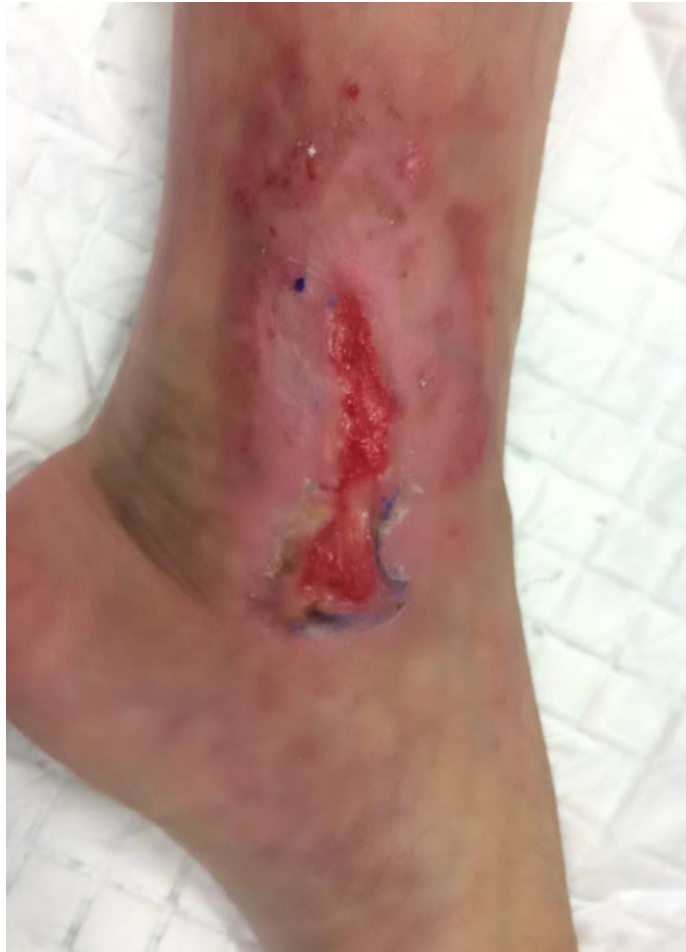

August – 19 - 2017



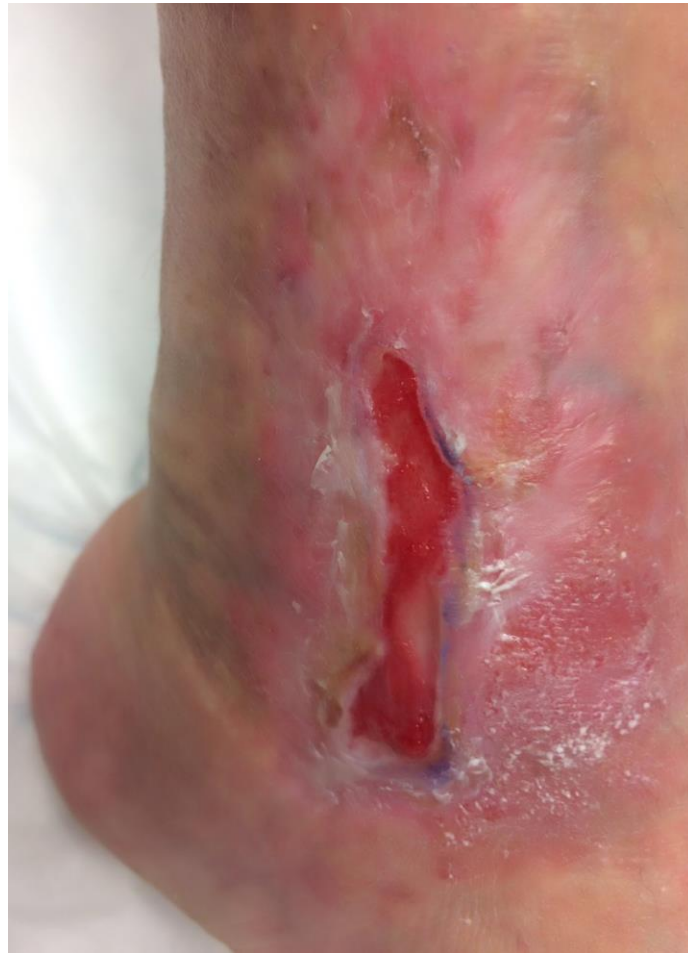

September – 1 - 2017



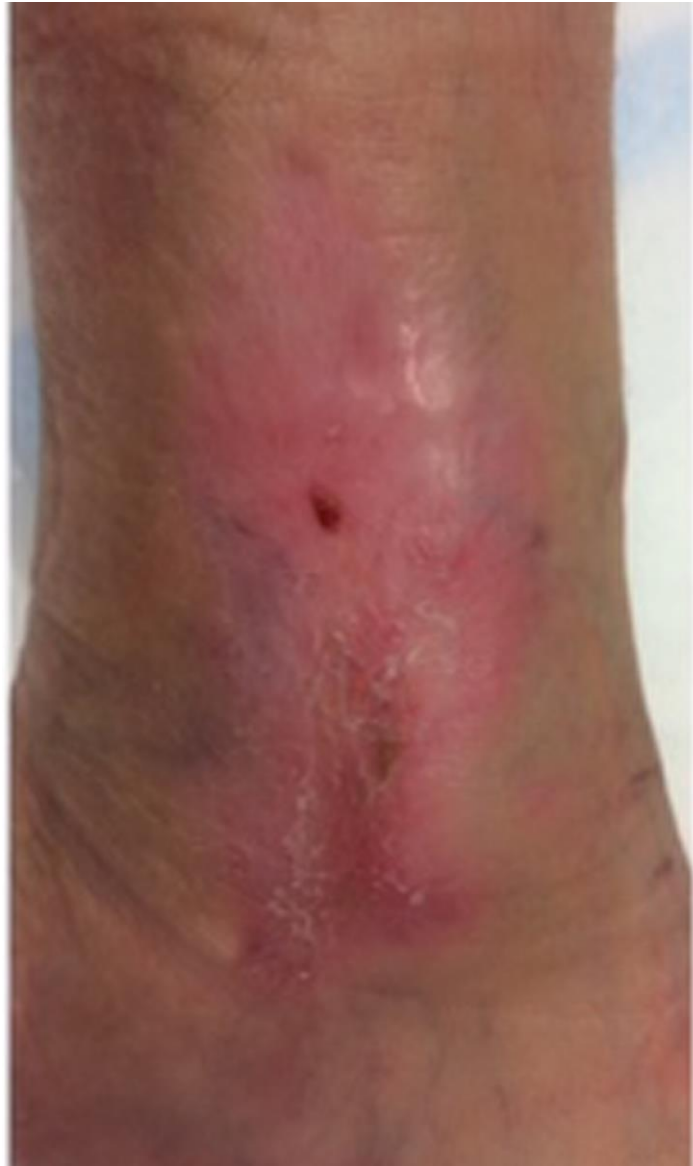

Total Healing in 4 months

Before



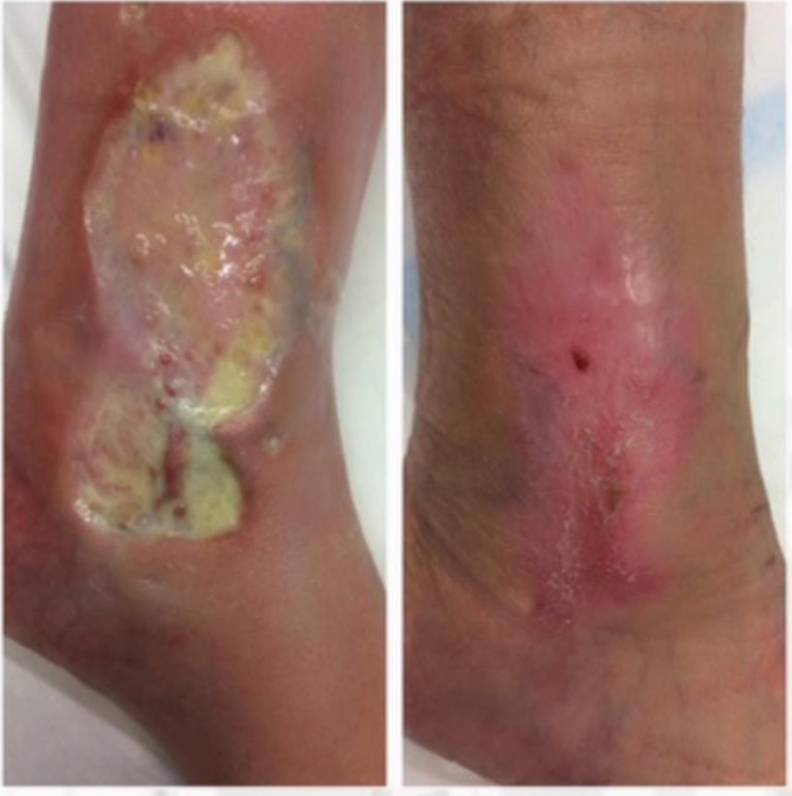

After

- NO hospitalization. All outpatient
- We did not use: Hyperbaric Oxygen, Platelet ``growth Factors, or Vac System
- No skin graft

Treatment Rendered:

1. Wound Debridement
2. Oral Antibiotics
3. Ultrasound guided sclerotherapy of the varicose vein feeding the Venous Leg Ulcer
4. EVLT Greater Saphenous Veins
5. UNNA Boot (Compression Bandage) - Two (2) times per week

Case #5: Chronic Wound of heel with exposed Achilles tendon for 3 months

Patient had been advised (elsewhere) to do Skin-flap surgery!



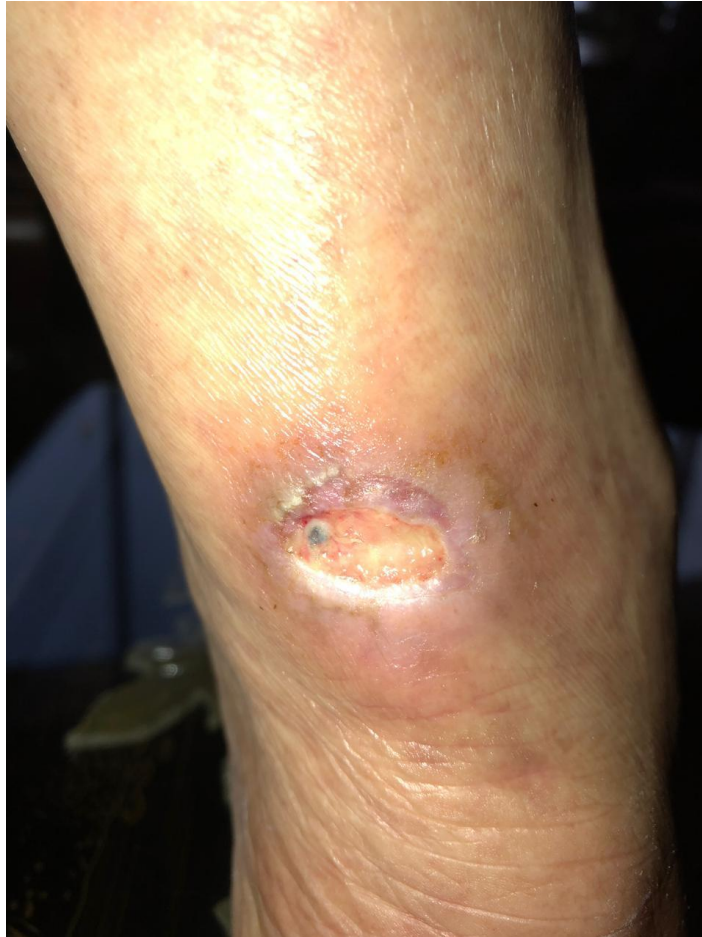

August – 12 – 2018

August – 27 – 2018



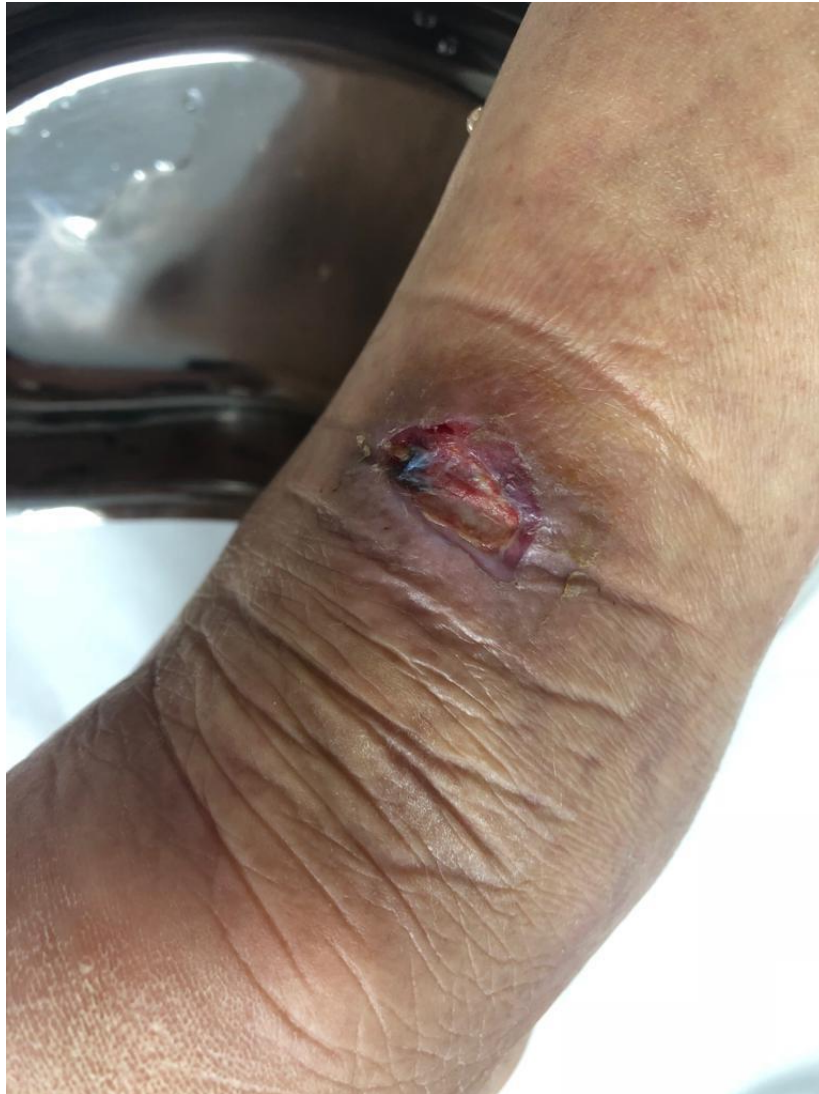

September – 3 – 2018



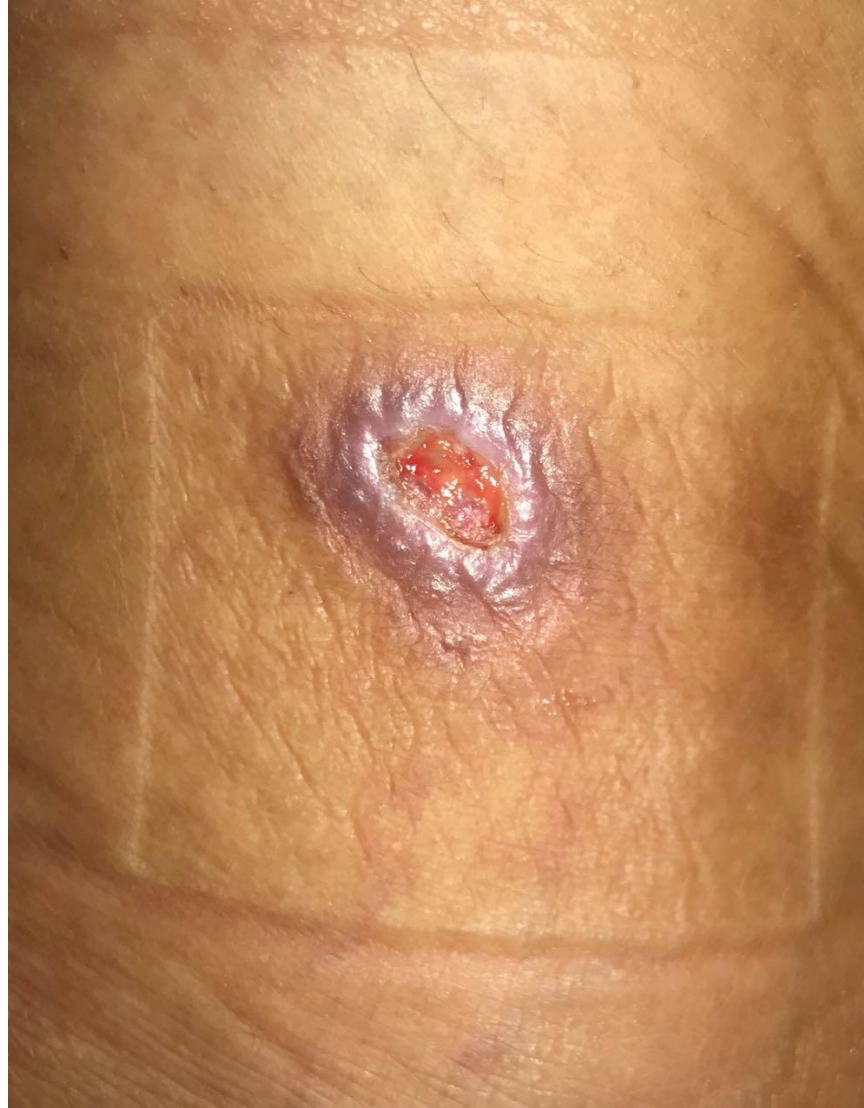

September – 17 – 2018



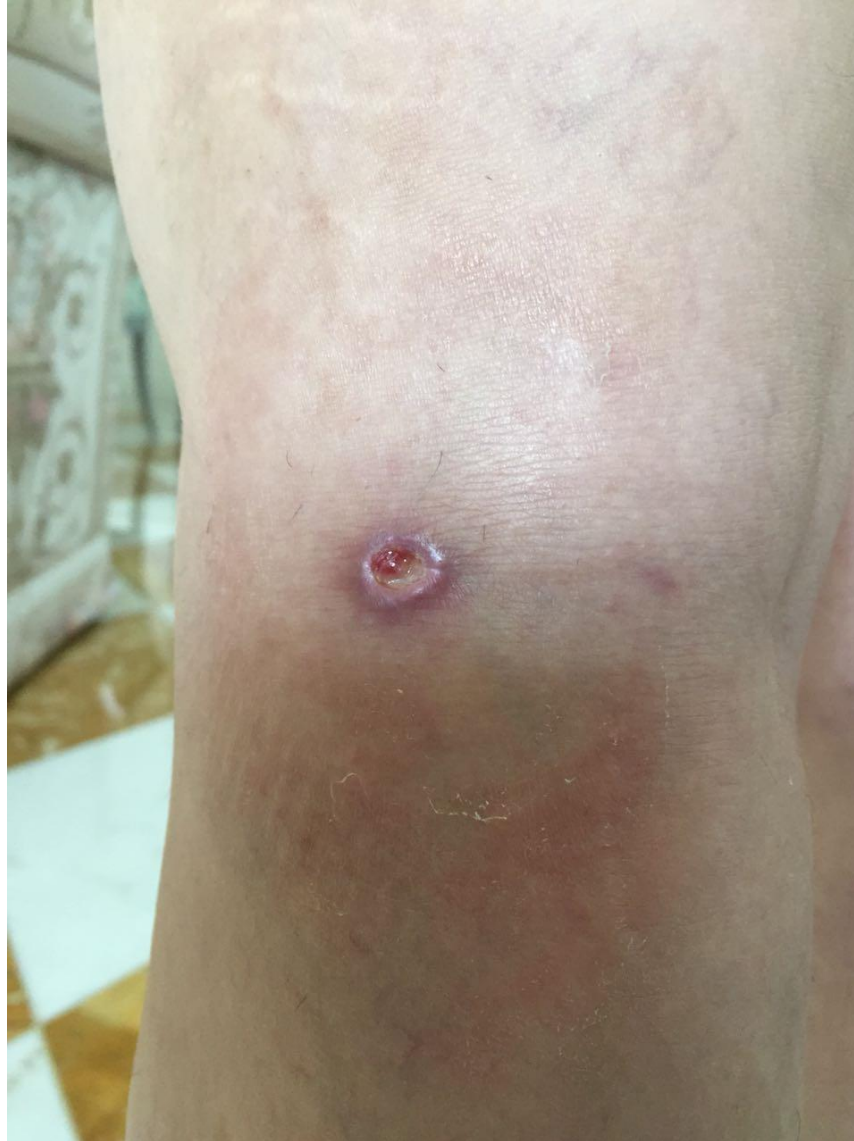

September – 26 – 2018



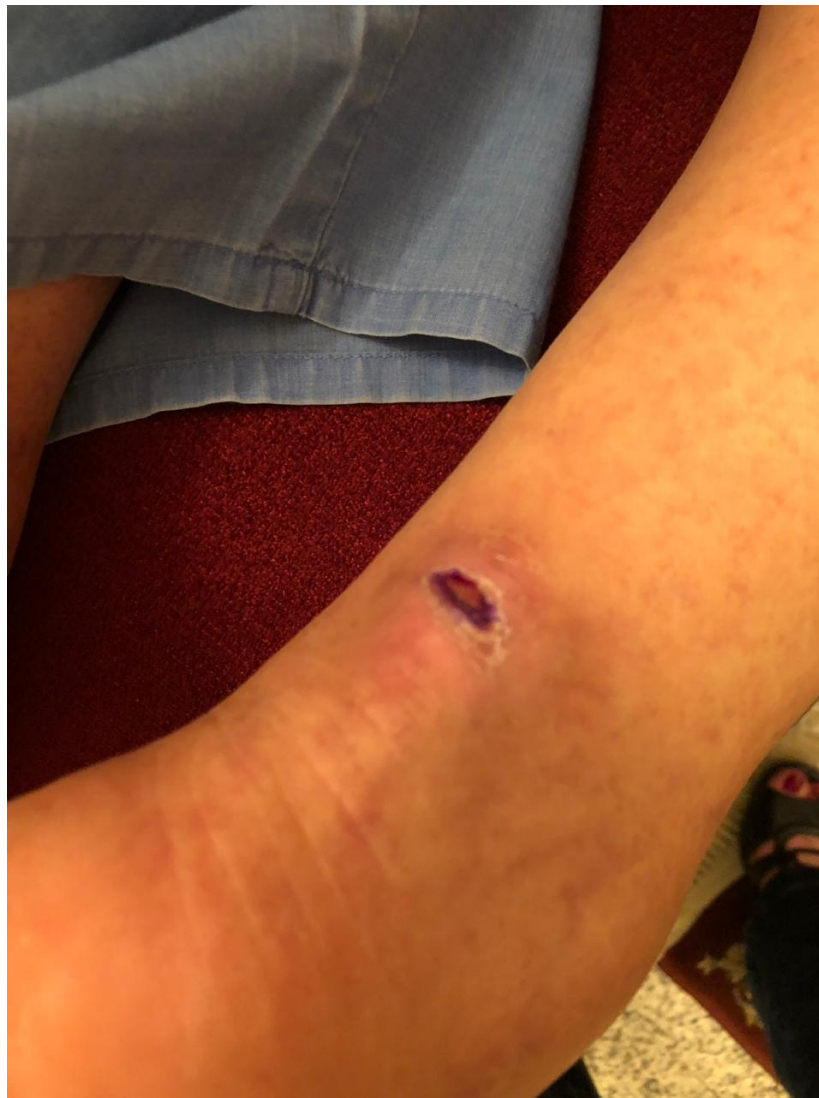

Total Healing in 29 days



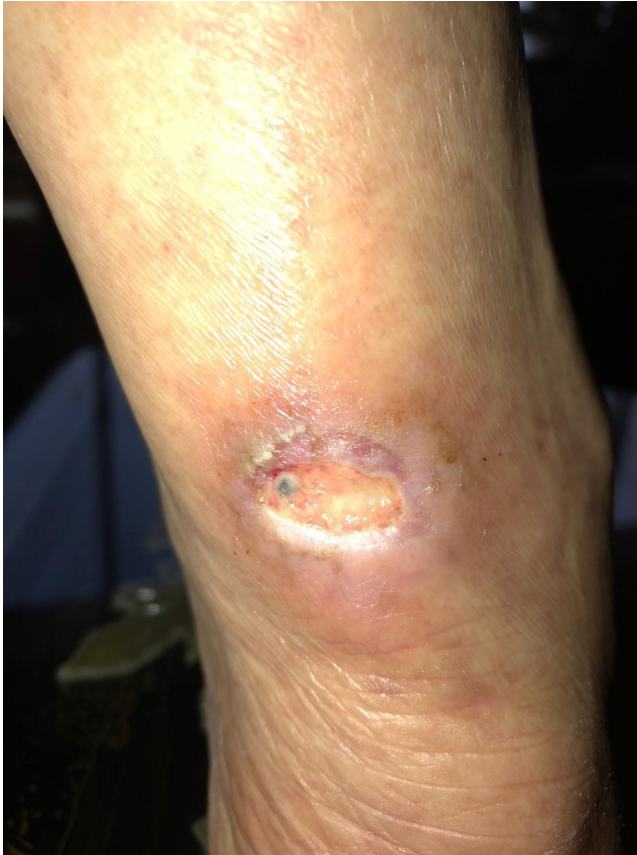

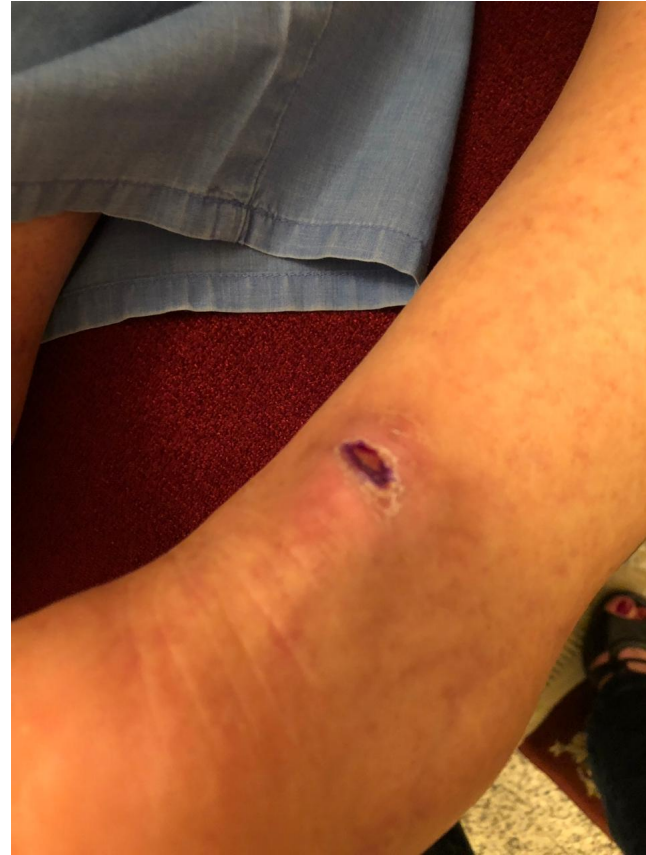

Treatment Rendered:

1. Off-loading
2. Wound debridement
3. Simple wound care

**KEEP
CALM
AND
PRACTICE**

BASIC MEDICINE